Contents lists available at ScienceDirect

Injury

journal homepage: www.elsevier.com/locate/injury



Cerebral fat emboli: A trigger of post-operative delirium[☆]

George Cox^a, Christopher Tzioupis^a, Giorgio Maria Calori^b, James Green^a, David Seligson^c, Peter V. Giannoudis^{a,*}

¹Academic Department of Trauma & Orthopaedics, School of Medicine, University of Leeds, Leeds, UK ^bAcademic Department of Trauma & Orthopaedics, School of Medicine, University of Milan, Milan, Italy ^cAcademic Department of Trauma & Orthopaedics, School of Medicine, University of Louisville, KY, USA

ARTICLE INFO

Keywords: Cerebral fat embolism Post-operative confusion Intramedullary nailing Cognitive dysfunction

ABSTRACT

Accumulating evidence implicates cerebral fat embolism (CFE) as a causative agent in post-operative confusion (POC). CFE occurs following orthopaedic procedures including, intra-medullary (IM) nailing and total joint arthroplasty (TJA). The incidence of CFE is high (59–100% TJA) and the resulting POC is associated with higher overall complication rates. Cognitive dysfunction improves in many patients but can persist – with potentially disastrous outcomes. The pathomechanics of CFE implicate circulating lipid micro-emboli (LME) that are forced from IM depots by instrumentation/nailing. Passage to the left side of the heart is possible through intra-cardiac or arteriovenous shunts in the lung. LME are propelled to the brain where they cause disruption via ischemia or by alterations in the blood-brain-barrier – causing cerebral oedema. Prevention of CFE follows established practices for preventing FES and consideration of additional techniques to remove resident fat and reduce IM pressures. When CFE occurs supportive treatment should be established.

© 2011 Elsevier Ltd. All rights reserved.

Introduction

Post-operative confusion is common following orthopaedic operations with a recent systemic review finding post-operative delirium levels of 3.6–28.3% following elective procedures and 4–53.3% following hip fracture surgery.¹ Confusion may be secondary to systemic dysfunction, as can occur in hypoxia and hypotension, or be due to neurological pathology.² One neurological cause of post-operative confusion that has been highlighted in recent medical literature is cerebral fat embolism (CFE).^{3–8}

CFE occurs when lipid micro-emboli (LME) are propelled, via the blood stream, to lodge in the brain. It was first noted as part of the fat embolism syndrome (FES)⁹ but has since been shown to arise in circumstances where the full-blown syndrome is not evident. It should be noted that although FES syndrome is relatively rare, fat emboli (FE) are common following fracture.^{10,11} In addition to this many orthopaedic procedures have been implicated in producing FE and causing CFE including, IM nailing of femoral fractures³, hip fracture surgery⁴, total knee replacement (TKR)⁵, and cemented/uncemented total hip replacement (THR).^{6,7,12} The incidence of this problem is high with 59% to 100% of patients

* Corresponding author: Professor P.V. Giannoudis BSc, MB, MD, FRCS, Department of Trauma and Orthopaedics, Academic Unit, Clarendon Wing, Leeds Teaching Hospitals NHS Trust, Great George Street, Leeds, LS1 3EX, United Kingdom, Tel.: +44 0113-3922750 during total joint arthroplasty (TJA) having evidence of cerebral emboli. In these studies 41% to 75% had a measurable decrease in their cognitive state in the first post-operative week or at discharge.^{5,13} This condition was seen to persist in 18 to 45% of patients at 3 months.^{5,14}

In the acute setting this reduction in cognitive ability makes additional impacts on overall patient morbidity and demands on nursing care.¹⁵ Many patients improve after the immediate post-operative period⁸ but prolonged neurological compromise can occur.^{16,17} Persistent cognitive changes are now known to be associated with higher three month and first year mortality rates than those of unaffected patients.² Post-operative confusion is also associated with poorer outcomes, higher complication rates and longer bed occupancy in patients undergoing lower limb TJA.^{5,8} It is noted that the elderly have an increased incidence, and decreased ability to recover from this effect.²

Exact costing of this complication is beyond the scope of this paper, however, a recent study found average costs per day among "non-orthopaedic" patients with delirium exceeded 2½ times the costs among patients without.¹⁸ The increased length of admission, complication rates and levels of nursing care make a significant impact on the resources of the healthcare provider.

It is thus clear that post-operative cognitive changes of patients should be of great interest to the treating orthopaedic surgeon as it may be the harbinger of a disastrous outcome. The roles of pathomechanics, prevention and treatment of CFE in orthopaedic patients are incompletely understood and form the subject of this study.



E-mail address: pgiannoudi@aol.com (P.V. Giannoudis).

The pathomechanics of CFE

The sources of embolic fat have traditionally had two longstanding contending hypotheses when described as part of FES – one mechanical¹⁹ and one biochemical.²⁰ The mechanical theory explains the observed incidence of fat embolism (FE) following pelvic and long bone fractures^{21–23} and during processes that increase intra-medullary (IM) pressures, including the reaming/nailing of long bones.^{24–26} The biochemical theory, with mediation via lipases releasing free fatty acids²⁷, accounts for the incidence following non-fracture pathology including soft tissue trauma^{28,29}, burns³⁰ and pancreatitis.³¹

Fat passes into the venous system and thus into the right side of the heart where it is propelled to the lung capillary bed.^{9,21-23} This embolization of pulmonary vasculature causes ventilation/perfusion mismatching.^{32,33} This, with the possible complication of adult respiratory distress syndrome (ARDS)³⁴ accounts for the respiratory compromise that is seen in FES.

Fat is then able to pass into the left side of the heart where it is embolized to the end organs, including the brain^{35,36}, skin³⁶ and kidneys.^{35,36} The mechanism for this occurrence is controversial, with many studies citing a patent foramen ovale (PFO) as the cause, allowing right to left cardiac shunt.^{37,38} CFE has however been found in patients^{5,13,39-42} and animal models⁴³ without this abnormality. An explanation for this is the existence of arteriovenous (AV) anastomoses in the lung.⁴⁴ Several studies have suggested AV recruitment in exercise⁴⁵⁻⁴⁸ and hypoxia⁴⁹, with a corresponding reduction in shunting in the hyperoxic state.⁵⁰ In addition to this, transpulmonary passage of molecules exceeding diameter of pulmonary capillaries $(7-10 \ \mu m)^{51,52}$ has been shown, in healthy humans at exercise (radio-labelled, macroaggregated albumin (45 μ m))⁵³ and in cadaveric lungs (microspheres 25 and 50 μ m) at physiological pressures.⁵⁴ Furthermore, it should be noted that LME are able to deform in shape, allowing access to available vascular apertures, as is shown at section⁴¹ and by video microscopy (http://www.anesthesia-analgesia.org/cgi/content/full/97/ 6/1789/DC1).43 This phenomenon explains the findings of one study, in dogs, 3-hours post-bilateral hip replacement, where fat had penetrated the brain, heart and kidney of every canine specimen but no 15 μ m spheres had accessed the arterial circulation.⁵⁵

Embolization of the brain causes LME to become lodged in the capillary bed – with this abnormality sometimes referred to as small capillary arteriolar dilatations (SCADS), which are seen at histological sectioning.^{56–59} This blockage to blood flow may cause local ischaemia, as is seen with other embolic types of stroke⁶⁰ and is one possible mechanism for cerebral compromise. Another proposed mechanism, which has been suggested by animal models, is that LME alter the permeability of the blood brain barrier (BBB) causing post-operative cerebral oedema.^{61,62} An overview of the pathomechanics of CFE can be seen in Fig. 1.

Investigating LME & CFE

Much of our knowledge of LME follows investigation of patients who have experienced cardiopulmonary bypass (CPB). CPB has been shown to be associated with high levels of post-operative confusion with this effect thought to be secondary to microemboli to the brain.^{60,63,64} These microemboli may be of lipid origin from scavenged "shed blood"^{35,65–67}, or non-lipid from atheromatous aortic plaques or gaseous bubbles from the CPB machine.⁶⁸

Real-time measurement of emboli has been established using transcranial Doppler (TCD) looking for high-intensity transient signals (HITS). HITS have been shown to positively correlate CFE^{64,69} and are the chosen method of investigation of many papers.^{5,14,65,69} The appearance of CFE can also be seen using magnetic resonance imaging (MRI)^{70,71} and high-resolution computer topography (CT)

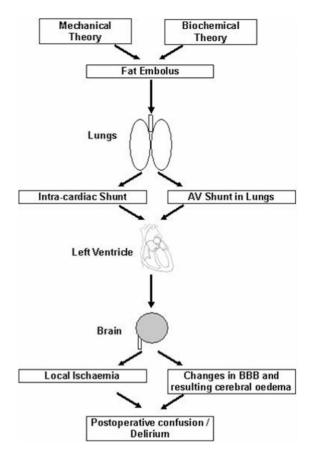

Fig. 1. An overview of the pathomechanics of Cerebral Fat Embolism (CFE).

scanning⁷² – with MRI being the recommended imaging modality showing the "starfield pattern" of multiple punctate hyperintensities on diffusion-weighted (DWI) and T2-weighted imaging.^{71,73}

Preventing & treating CFE

Prevention

Attempts to reduce the production of FE have been attempted ever since recognition of its presence and potential sequelae. Movement of fracture ends has been shown to release showers of fat emboli74 and this has led to the principle of early stabilization of long bone fractures - with timing of definitive surgery being determined by the physiological status of the patient.⁷⁵ Techniques have been adapted to try and prevent raised IM pressures during IM nailing of fractures, including the slow insertion of hollow nails.⁷⁶ Whether reaming prior to nail insertion increases LME is controversial with a recent review suggesting the evidence is inconclusive.²⁵ Techniques to try and prevent raised IM pressures have been attempted including; distal venting, which may reduce IM pressures by 50–90%⁷⁷ and changes in reamer design, including narrower reamers allowing debris to "flow by".⁷⁸ Innovative modifications in hardware have culminated in the reamer irrigator aspirator (RIA) which in addition to reducing IM pressures also removes resident fat and as such may be of particular use.⁷⁹⁻⁸⁵

Although these methods have been developed for the trauma patient they have been adapted in elective orthopaedics where IM instrumentation is necessary. The incidence of HITS is reduced in cemented THR when a cannula attached to a vacuum has been placed distal to the femoral prosthesis during cementing.⁸⁶ A similar reduction is seen in TKR using computer-assisted surgery (without IM jig)⁸⁷ or by using RIA prior to standard IM jig placement.⁸⁸

Attempts to reduce LME have not rested with surgical techniques as it has been shown that a reduction of embolic load can be achieved when scavenged "shed blood" is passed through a "cellsaver" prior to infusing the patient.^{65–67,89} Patients transfused with processed blood from which micro lipid particles were removed showed a significant difference (P < 0.038) in cognitive dysfunction at 6 weeks when compared to those patients that did not receive cleansed blood.⁸⁹ An additional study found the relative number of fat globules circulating in the cerebral vasculature correlated to a reduction in prefrontal activation assessed by MRI.⁹⁰ The use of a mechanical filter in the venous system has been suggested to reduce the load of emboli during IM nailing in a canine model⁹¹ but is unproven in the clinical setting.

Treatment

The management of FES has traditionally concentrated on prevention and support for the respiratory compromise.⁹² Attempts to modify the effect of FES at the lung have included steroids^{93,94}, anticoagulants^{95,96}, ethanol and dextrose⁹⁷ all of which have dubious effectiveness. Of the experimental techniques, including anticytokines⁹⁸, antibodies to adhesion proteins⁹⁹ and blockade of tissue factors¹⁰⁰ only activated protein C (APC) has been approved for use in humans.¹⁰¹ APC does increase the risk of haemorrhage and as such may be of limited use in trauma/orthopaedic surgery.¹⁰¹ The effect of these interventions on CFE has not been established. What has been established is that all patients with cerebral pathology should have adequate perfusion, oxygenation and access to appropriate nursing. This supportive treatment with an emphasis on prevention should be the focus of management.

Conclusions

CFE is of significance to the orthopaedic surgeon given its frequency and the increase in overall patient morbidity/mortality associated with its presence.^{102–112} Accumulating evidence implicates circulating LME, forced from IM depots, as an agent of neurological injury. The movement of LME to the left side of the heart is possible through an intra-cardiac shunt, e.g. a PFO, or via AV shunts in the lung. Disruption of normal brain activity may be due in part to ischemia and in part to alterations in the BBB and resulting cerebral oedema. Preventing CFE follows traditional guidelines for preventing FES but with consideration of additional techniques – to remove resident fat or reduce IM pressures before LME are displaced systemically, causing harm. When CFE occurs supportive treatment should be established, with keen follow-up to search for associated complications. CFE, like FES remains a case where prevention is better than cure.

Conflict of interest

The authors declare that there is no conflict of interest

References

- 1. Bruce AJ, Ritchie CW, Blizard R, et al. The incidence of delirium associated with orthopedic surgery: a meta-analytic review. Int Psychogeriatr 2007;19(2):197–214.
- Monk TG, Weldon BC, Garvan CW, et al. Predictors of cognitive dysfunction after major noncardiac surgery. Anesthesiology 2008;108(1):18–30.
- Forteza AM, Koch S, Romano JG, et al. Transcranial doppler detection of fat emboli. Stroke 1999;30(12):2687–91.
- Barak M, Kabha M, Norman D, et al. Cerebral microemboli during hip fracture fixation: a prospective study. Anesth Analg 2008;107(1):221–5.
- Rodriguez RA, Tellier A, Grabowski J, et al. Cognitive dysfunction after total knee arthroplasty: effects of intraoperative cerebral embolization and postoperative complications. J Arthroplasty 2005;20(6):763–71.
- Koessler MJ, Pitto RP. Fat embolism and cerebral function in total hip arthroplasty. Int Orthop 2002;26(5):259–62.

- Ozelsel TJ, Tillmann Hein HA, Marcel RJ, et al. Delayed neurological deficit after total hip arthroplasty. Anesth Analg 1998;87(5):1209–10.
- Zakriya K, Sieber FE, Christmas C, et al. Brief postoperative delirium in hip fracture patients affects functional outcome at three months. Anesth Analg 2004;98(6):1798–802.
- 9. Gurd AR, Wilson RI. Fat-embolism syndrome. Lancet 1972;2(7770):231-2.
- 10. Gurd AR. Fat embolism: an aid to diagnosis. J Bone Joint Surg Br 1970;52(4):732-7.
- 11. Allardyce DB, Meek RN, Woodruff B, et al. Increasing our knowledge of the pathogenesis of fat embolism: a prospective study of 43 patients with fractured femoral shafts. J Trauma 1974;14(11):955–62.
- 12. Gelinas JJ, Cherry R, MacDonald SJ. Fat embolism syndrome after cementless total hip arthroplasty. J Arthroplasty 2000;15(6):809–13.
- Sulek CA, Davies LK, Enneking FK, et al. Cerebral microembolism diagnosed by transcranial Doppler during total knee arthroplasty: correlation with transesophageal echocardiography. Anesthesiology 1999;91(3):672–6.
- Koch S, Forteza A, Lavernia C, et al. Cerebral fat microembolism and cognitive decline after hip and knee replacement. Stroke 2007;38(3):1079– 81.
- Williams MA, Holloway JR, Winn MC, et al. Nursing activities and acute confusional states in elderly hip-fractured patients. Nurs Res 1979;28(1):25– 35.
- Gray AC, White TO, Christie J, et al. Cerebral emboli and cognitive function following long bone fractures and intramedullary stabilisation. Orthopaedic Trauma Association Annual Meeting 2005.
- Kim KC, Hwang DS, Shin HD. Post-traumatic cerebral fat embolism prior to operative repair of femoral and tibial fractures. Orthopedics 2008;31(2):170.
- Leslie DL, Marcantonio ER, Zhang Y, et al. One-year health care costs associated with delirium in the elderly population. Arch Intern Med 2008;168(1):27–32.
- 19. Gauss H. The pathology of fat embolism. Arch Surg 1924;9:592-605.
- Lehman EP, Moore RM. Fat embolism, including experimental production without trauma. Arch Surg 1927;14(3):621–62.
- Gossling HR, Pellegrini VD Jr Fat embolism syndrome: a review of the pathophysiology and physiological basis of treatment. Clin Orthop Relat Res 1982;(165):68–82.
- Gitin TA, Seidel T, Cera PJ, et al. Pulmonary microvascular fat: the significance? Crit Care Med 1993;21(5):673–77.
- Sevitt S. Fat embolism. In: Clar C, Badger F, Sevitt S (eds), Modern Trends in Accident Surgery and Medicine. London: Butterworth & CoF; 1959, pp 214–27.
- Christie J, Robinson CM, Pell AC, et al. Transcardiac echocardiography during invasive intramedullary procedures. J Bone Joint Surg Br 1995;77(3):450–5.
- Giannoudis PV, Tzioupis C, Pape HC. Fat embolism: the reaming controversy. Injury 2006;37(Suppl 4):S50–8.
- Talucci RC, Manning J, Lampard S, et al. Early intramedullary nailing of femoral shaft fractures: a cause of fat embolism syndrome. Am J Surg 1983;146(1):107-11.
- Fabian T. Unraveling the fat embolism syndrome. N Engl J Med 1993;329: 961-6.
- Hiss J, Kahana T, Kugel C Beaten to death: why do they die? J Trauma 1996;40(1):27–30.
- Nichols GR 2nd, Corey TS, Davis GJ. Nonfracture-associated fatal fat embolism in a case of child abuse. J Forensic Sci 1990;35(2):493–99.
- Emson HE Fat embolism studied in 100 patients dying after injury. J Clin Pathol 1958;11(1):28–35.
- Guardia SN, Bilbao JM, Murray D, et al. Fat embolism in acute pancreatitis. Arch Pathol Lab Med 1989;113(5):503–6.
- 32. Tierney RBH. Bone-marrow embolism J Clin Pathol 1952;5(1):63-66.
- Schemitsch EH, Turchin DC, Anderson GI, et al. Pulmonary and systemic fat embolization after medullary canal pressurization: a hemodynamic and histologic investigation in the dog. J Trauma 1998;45(4):738–42.
- 34. Mellor A, Soni N. Fat embolism. Anaesthesia 2001;56(2):145-54.
- Brondén B, Dencker M, Allers M, et al. Differential distribution of lipid microemboli after cardiac surgery. Ann Thorac Surg 2006;81(2):643–8.
- 36. Glover P, Worthley LI. Fat embolism, 1. Crit Care Resusc 1999;1(3):276-84.
- Pell AC, Hughes D, Keating J, et al. Brief report: fulminating fat embolism syndrome caused by paradoxical embolism through a patent foramen ovale. N Engl J Med 1993;329(13):926-9.
- 38. Etchells EE, Wong DT, Davidson G, et al. Fatal cerebral fat embolism associated with a patent foramen ovale. Chest 1993;104(3):962–3.
- Byrick RJ. Causes of brain injury during orthopedic surgery. Can J Anaesth 2004;51(9):867–70.
- 40. Narimatsu E, Kawamata M, Hase M, et al. Severe paradoxical intracranial embolism and pulmonary emboli during hip hemiarthroplasty. Br J Anaesth 2003;91(6):911–3.
- 41. Kamenar E, Burger PC. Cerebral fat embolism: a neuropathological study of a microembolic state. Stroke 1980;11(5):477-84.
- McIntyre K, French S, Rose TH, et al. Case report: acute postoperative neurological impairment from fat embolism syndrome. Can J Anaesth 2007;54(4):296–300.

- Byrick RJ, Kay JC, Mazer CD, et al. Dynamic characteristics of cerebral lipid microemboli: videomicroscopy studies in rats. Anesth Analg 2003;97(6):1789–94.
- 44. Tobin CE. Arteriovenous shunts in the peripheral pulmonary circulation in the human lung. Thorax 1966;21(3):197–204.
- Lovering AT, Stickland MK, Eldridge MW. Intrapulmonary shunt during normoxic and hypoxic exercise in healthy humans. Adv Exp Med Biol 2006;588:31–46.
- Stickland MK, Welsh RC, Haykowsky MJ, et al. Intra-pulmonary shunt and pulmonary gas exchange during exercise in humans. J Physiol 2004;561:321– 329.
- Eldridge MW, Dempsey JA, Haverkamp HC, et al. Exercise-induced intrapulmonary arteriovenous shunting in healthy humans. J Appl Physiol 2004;97:797–805.
- Stickland MK, Lovering AT, Eldridge MW. Exercise-induced arteriovenous intrapulmonary shunting in dogs. Am J Respir Crit Care Med 2007;176(3):300– 5 [Epub 2007 May 3].
- Lovering AT, Romer LM, Haverkamp HC, et al. Intrapulmonary shunting and pulmonary gas exchange during normoxic and hypoxic exercise in healthy humans. J Appl Physiol 2008;104(5):1418–25.
- Lovering AT, Stickland MK, Amann M et al. Hyperoxia prevents exerciseinduced intrapulmonary arteriovenous shunt in healthy humans. J Physiol 2008;586(Pt 18):4559–65.
- Weibel ER. Morphometric analysis of the number, volume and surface of the alveoli and capillaries of the human lung. Zellforsch Mikrosk Anat 1962;57:648–66.
- Weibel ER. Morphometrics of the lung. In: Handbook of Physiology. Respiration. Washington, DC: American Physiological Society; 1964, sect 3, vol I, chapt 7, pp 285–307.
- Lovering AT, Haverkamp HC, Romer LM, et al. Transpulmonary passage of 99mTc macroaggregated albumin in healthy humans at rest and during maximal exercise. J Appl Physiol 2009;106(6):1986–92.
- 54. Lovering AT, Stickland MK, Kelso AJ, et al. Direct demonstration of 25- and 50-μm arteriovenous pathways in healthy human and baboon lungs. Am J Physiol Heart Circ Physiol 2007;292: H1777-81.
- Byrick RJ, Mullen JB, Mazer CD, et al. Transpulmonary systemic fat embolism. Studies in mongrel dogs after cemented arthroplasty. Am J Respir Crit Care Med 1994;150(5 Pt 1):1416–22.
- Brown WR, Moody DM, Challa VR, et al. Histologic Studies of Brain Microemboli in Humans and Dogs After Cardiopulmonary Bypass. Echocardiography 1996;13(5):559–566.
- Jacobsson M, Bengtsson A. Fat embolism and autologous blood transfusions in orthopaedic surgery. Curr Anaesth Crit Care 2004;15(2):87–93.
- Moody DM, Brown WR, Challa VR, et al. Brain microemboli associated with cardiopulmonary bypass: a histologic and magnetic resonance imaging study. Ann Thorac Surg 1995;59:1304–7.
- Fearn SJ, Pole R, Wesnes K, et al. Cerebral injury during cardiopulmonary bypass: emboli impair memory. J Thorac Cardiovasc Surg 2001;121(6):1150– 60.
- Mayzel-Oreg O, Omae T, Kazemi M, et al. Microsphere-induced embolic stroke: an MRI study. Magn Reson Med 2004;51(6):1232–8.
- 61. Stump DA. Embolic factors associated with cardiac surgery. Seminars in Cardiothoracic and Vascular Anesthesia 2005;9(2):151–52.
- 62. Harris DN, Oatridge A, Dob D, et al. Cerebral swelling after normothermic cardiopulmonary bypass. Anesthesiology 1998;88(2):340–5. Links
- Babikian VL, Wolf PA. Retinal and cerebral microembolism during onpump and off-pump coronary artery bypass graft surgery. Circulation 2005;112(25):3816–7.
- 64. Hanzawa K, Kitamura M, Ohzeki H et al. High-intensity transient signals indicate a risk of cerebral embolism during left ventricular assist devices Ann Thorac Surg 2000;70:1793 (abstract)
- Booke M, Fobker M, Fingerhut D, et al. Fat elimination during intraoperative autotransfusion: an in vitro investigation. Anesth Analg 1997;85:959–62.
- Booke M, Van Aken H, Storm M, et al. Fat elimination from autologous blood. Anesth Analg 2001;92:341–343.
- Brooker RF, Brown WR, Moody DM, et al. Cardiotomy suction: a major source of brain lipid emboli during cardiopulmonary bypass. Ann Thorac Surg 1998;65:1651–55.
- 68. Stroobant N, Van Nooten G, Van Belleghem Y, et al. Relation between neurocognitive impairment, embolic load, and cerebrovascular reactivity following on- and off-pump coronary artery bypass grafting. Chest 2005;127(6):1967–76.
- Martin KK, Wigginton JB, Babikian VL, et al. Intraoperative cerebral highintensity transient signals and postoperative cognitive function: a systematic review. Am J Surg 2009;197(1):55–63.
- Takahashi M, Suzuki R, Osakabe Y, et al. Magnetic resonance imaging findings in cerebral fat embolism: correlation with clinical manifestations. J Trauma 1999;46(2):324–7.
- Marshall GB, Heale VR, Herx L, et al. Magnetic resonance diffusion weighted imaging in cerebral fat embolism. Can J Neurol Sci 2004;31(3):417–21.

- 72. Malagari K, Economopoulos N, Stoupis C, et al. Highresolution CT findings in mild pulmonary fat embolism. Chest 2003;123(4):1196–1201.
- 73. Parizel PM, Demey HE, Veeckmans G, et al. Early diagnosis of cerebral fat embolism syndrome by diffusion-weighted MRI (starfield pattern). Stroke 2001;32(12):2942–4.
- 74. Tachakra SS, Potts D, Idowu A. Early operative fracture management of patients with multiple injuries. Br J Surg 1990;77(10):1194.
- Pape, HC, Giannoudis PV, Krettek C, et al. Timing of fixation of major fractures in blunt polytrauma role of conventional indicators in clinical decision making. J Orthop Trauma 2005;19(8):551–62.
- Peltier LF. Fat embolism following intramedullary nailing; report of a fatality. Surgery 1952;32(4):719–22.
- 77. Martin R, Leighton RK, Petrie D, et al. Effect of proximal and distal venting during intramedullary nailing. Clin Orthop Relat Res 1996;332:80–9.
- Müller C, Frigg R, Pfister U. Effect of flexible drive diameter and reamer design on the increase of pressure in the medullary cavity during reaming. Injury 1993;24(3):S40-7.
- 79. Joist A, Schult M, Frerichmann U, et al. A new irrigation-suction boring system facilities low-pressure intramedullary boring of isolated swine femurs. Unfallchirurg 2003;106(10):874–80.
- Joist A, Schult M, Ortmann C, et al. Rinsing-suction reamer attenuates intramedullary pressure increase and fat intravasation in a sheep model. J Trauma 2004;57(1):146–51.
- Pape HC, Zelle BA, Hildebrand F, et al. Reamed femoral nailing in sheep: does irrigation and aspiration of intramedullary contents alter the systemic response? J Bone Joint Surg Am 2005;87(11):2515–22.
- Giannoudis PV, Tzioupis C, Green J. Surgical techniques: how I do it? The Reamer/Irrigator/Aspirator (RIA) system. Injury 2009;40(11):1231–6.
- Giannoudis PV, Tan HB, Perry S, Tzioupis C, Kanakaris NK. The systemic inflammatory response following femoral canal reaming using the reamerirrigator-aspirator (RIA) device. Injury 2010;41(Suppl 2):S57–61.
- 84. Hartsock LA, Barfield WR, Kokko KP, Liles LL, Wind T, Green J, Giannoudis PV. Randomized prospective clinical trial comparing reamer irrigator aspirator (RIA) to standard reaming (SR) in both minimally injured and multiply injured patients with closed femoral shaft fractures treated with reamed intramedullary nailing (IMN). Injury 2010;41(Suppl 2):S94–8.
- Volgas DA, Burch T, Stannard JP, Ellis T, Bilotta J, Alonso JE. Fat embolus in femur fractures: a comparison of two reaming systems. Injury 2010;41(Suppl 2):S90–3.
- 86. Pitto RP, Hamer H, Fabiani R, et al. Prophylaxis against fat and bonemarrow embolism during total hip arthroplasty reduces the incidence of postoperative deep-vein thrombosis: a controlled, randomized clinical trial. J Bone Joint Surg Am 2002;84-A(1):39–48.
- Kalairajah Y, Cossey AJ, Verrall GM, et al. Are systemic emboli reduced in computer-assisted knee surgery? A prospective, randomised, clinical trial. J Bone Joint Surg Br 2006;88(2):198–202.
- Van Gorp CC, Falk JV, Kmiec SJ Jr, et al. The reamer/irrigator/aspirator reduces femoral canal pressure in simulated TKA. Clin Orthop Relat Res 2009;467(3):805–9.
- Djaiani G, Fedorko L, Borger MA, et al. Continuous-flow cell saver reduces cognitive decline in elderly patients after coronary bypass surgery. Circulation 2007;116(17):1888–95.
- 90. Abu-Omar Y, Cader S, Guerrieri Wolf L, et al. Short-term changes in cerebral activity in on-pump and off-pump cardiac surgery defined by functional magnetic resonance imaging and their relationship to microembolization. J Thorac Cardiovasc Surg 2006;132(5):1119–25.
- Mohanty K, Powell JN, Musso D, et al. The effect of a venous filter on the embolic load during medullary canal pressurization: A canine study. J Bone Joint Surg Am 2005;87(6):1332–7.
- Müller C, Rahn BA, Pfister U, et al. The incidence, pathogenesis, diagnosis, and treatment of fat embolism. 1: Orthop Rev 1994;23(2):107–17.
- Bederman S, Bhandari M, McKee M, et al. Do corticosteroids reduce the risk of FES in trauma patients? Orthopaedic Trauma Association Annual Meeting, 2005.
- 94. Bernard GR, Luce JM, Sprung CL, et al. High-dose corticosteroids in patients with the adult respiratory distress syndrome. N Engl J Med 1987;317(25):1565–70.
- Burhop KE, Selig WM, Beeler DA, et al. Effect of heparin on increased pulmonary microvascular permeability after bone marrow embolism in awake sheep. Am Rev Respir Dis 1987;136(1):134–41.
- 96. Laterre PF, Wittebole X, Dhainaut JF. Anticoagulant therapy in acute lung injury. Crit Care Med 2003;31(4):S329–36.
- 97. Shier MR, Wilson RF, James RE, et al. Fat embolism prophylaxis: a study of four treatment modalities. J Trauma 1977;17(8):621–9.
- 98. Ohlsson K, Bjork P, Bergenfeldt M, et al. Interleukin-1 receptor antagonist reduces mortality from endotoxin shock. Nature 1990;348:550–2.
- Walsh CJ, Carey PD, Cook DJ, et al. Anti-CD18 antibody attenuates neutropenia and alveolar capillary-membrane injury during gram-negative sepsis. Surgery 1991;110(2):205–11.
- 100. Welty-Wolf KE, Carraway MS, Miller DL, et al. Coagulation blockade prevents

sepsis-induced respiratory and renal failure in baboons. Am J Respir Crit Care Med 2001;164(10 Pt 1):1988–96.

- Bernard GR, Vincent JL, Laterre PF, et al. Efficacy and safety of recombinant human activated protein C for severe sepsis. N Engl J Med 2001;344(10):699–709.
- Leddy LR. Rationale for reduced pressure reaming when stabilizing actual or impending pathological femoral fractures: a review of the literature. Injury 2010;41(Suppl 2):S48–50.
- Beloosesky Y, Hershkovitz A, Guz A, Golan H, Salai M, Weiss A. Clinical characteristics and long-term mortality of occult hip fracture elderly patients. Injury 2010;41(4):343–7.
- Parker MJ, Pryor G, Gurusamy K. Hemiarthroplasty versus internal fixation for displaced intracapsular hip fractures: a long-term follow-up of a randomised trial. Injury 201041(4):370–3.
- 105. Matharu GS, Porter KM. Timing of surgery for hip fractures. Injury 2011;42(2):223-4.
- Kent MJ, Elliot RR, Taylor HP. Outcomes of trauma in centenarians. Injury 2009;40(4):358–61.
- 107. Hossain M, Neelapala V, Andrew JG. Results of non-operative treatment

following hip fracture compared to surgical intervention. Injury 2009;40(4): 418-21.

- Khan SK, Kalra S, Khanna A, Thiruvengada MM, Parker MJ. Timing of surgery for hip fractures: a systematic review of 52 published studies involving 291,413 patients. Injury 2009;40(7):692–7.
- Högel F, Gerlach UV, Südkamp NP, Müller CA. Pulmonary fat embolism after reamed and unreamed nailing of femoral fractures. Injury 2010;41(12):1317– 22.
- 110. Högel F, Kamer L, Schlegel U, Rahn B, Südkamp NP, Müller CA. Fat extravasation due to unreamed and experimentally reamed intramedullary nailing of the sheep femur. Injury 2009;40(7):718–21.
- 111. Gray AC, Torrens L, Christie J, Graham C, Robinson CM. Cerebral emboli and cognitive function after intramedullary fracture fixation. Injury 2009;40(7):742–5.
- 112. Mueller CA, Schlegel V, Hoegel F, Eckhardt C, Schlegel U, Rahn BA, Pfister U, Suedkamp NP. Cortical perfusion and local fat occlusion after intramedullary nailing of the ovine tibia – comparison of different surgical procedures. Injury 2009;40(7):760–6.